## **Post-Encephalitic Parkinsonism and Sleep Disorder Responsive to Immunological Treatment:** A Case Report

V. Brunetti<sup>1</sup>, E. Testani<sup>1</sup>, R. Iorio<sup>1</sup>, G. Frisullo<sup>1</sup>, M. Luigetti<sup>1</sup>, M. Ferilli<sup>1</sup>, D. Di Giuda<sup>2</sup>, G. Della Marca<sup>1</sup>. <sup>1</sup>Institute of Neurology; Catholic University, Rome, Italy.

<sup>2</sup>Institute of Nuclear Medicine; Catholic University, Rome, Italy.

Introduction: Post-encephalitic parkinsonism (PEP) immune-mediated has an pathogenesis. PEP was associated with encephalitis lethargica, also known as von Economo disease.

**Case report**: An elderly man developed fever and a neurological syndrome consistent with an encephalitis of undetermined etiology, likely viral. He rapidly recovered but successively, within 2 to 4 weeks from the onset, he presented a neurological disorder, characterized by lethargy and parkinsonism, suggestive of encephalitis lethargica—PEP.

EEG recordings showed different pattern: during wake, bilateral, reactive alpha activity was present (Figure 1A). During lethargic periods theta activity predominated on the posterior areas, whereas alpha was predominantly anterior; sporadic vertex spikes were observed (Figure 1B). During sleep, NREM and REM sleep patterns were observed (Figure 1C). Polysomnographic monitoring was consistent with a severe disruption of sleep: the sleepwake cycle was fragmented, and the NREM-REM ultradian cycle was irregular (Figure 2A). Brain MRI performed at day 15 showed hyperintense signal in T2-weighted imaging in the hippocampi and in the thalami bilaterally (Figure 3B). Patient's serum and CSF were tested for IgG specific to GAD65 and onconeural, synaptic or unclassified antigens by indirect immunofluorescence on frozen sections of mouse brain and by cell-based assays. IgG from the patient's serum bound to the neuropil of mouse brainstem, in particular in the mesencephalon, suggesting the presence of IgG specific for an unclassified neuronal antigen (Figure 3C).

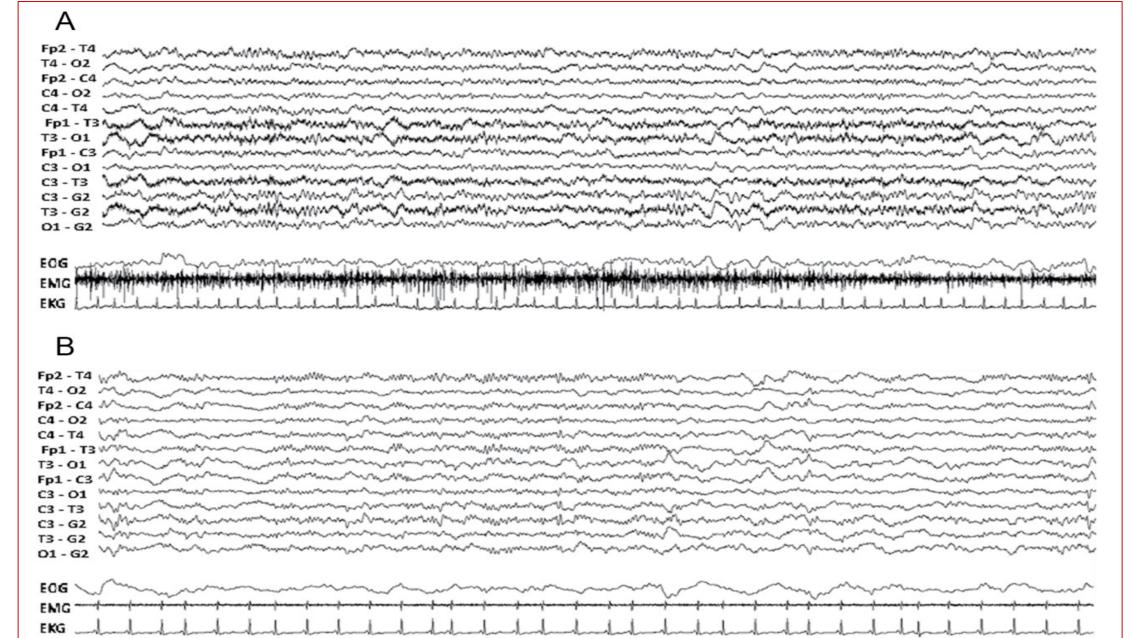



Fondazione Policlinico Universitario A. Gemelli Università Cattolica del Sacro Cuore

Therefore, immunologic treatment with Igiv was started resulting, within 7 days, in an improvement of motor performance, reduction of lethargy and amelioration of the sleepwake behavior. MRI performed at day 30 was normal (Figure 3B).

A follow-up evaluation was performed 2 months later: the patient had fully recovered and PSG demonstrated a substantially normal sleep-wake pattern (Figure 2C).

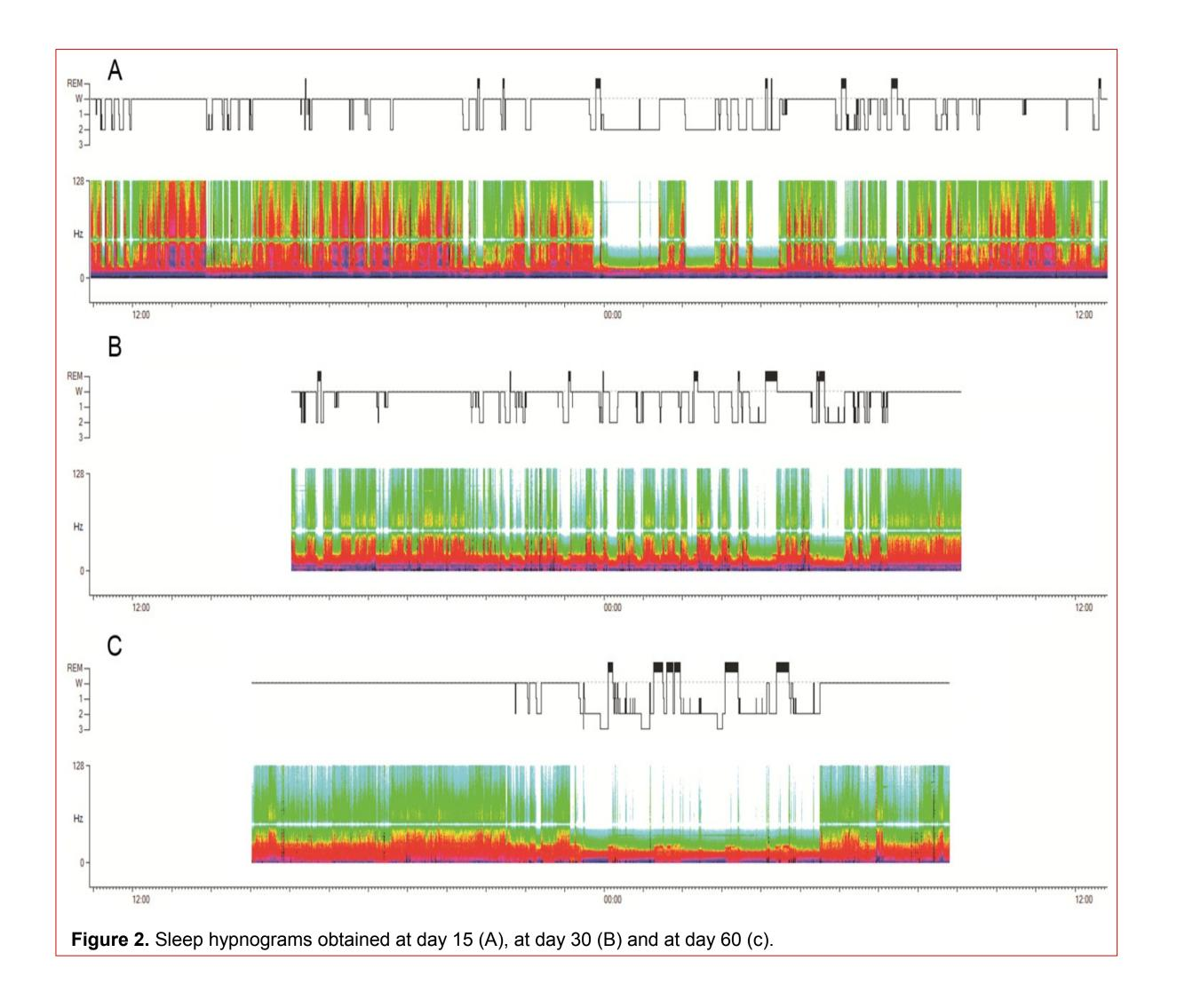

Fp2 - T4 🔨	······································	man	~~~~~~~~~~~~~~~~~~~~~~~~~~~~~~~~~~~~~~	······································	mmmm	mmmmm
T4 - O2 🗠	man man and the second			man man	~~~~~~~~~~~~~~~~~~~~~~~~~~~~~~~~~~~~~~	m m m
Fp2 - C4 ~~	www.www.www.www.www.www.	man por por	~~~~~~~~~~~~~~~~~~~~~~~~~~~~~~~~~~~~~~		s manus market	~~~~~~~~~~~~~~~~~~~~~~~~~~~~~~~~~~~~~~
C4-02 \	more many many many many many many many many		man	~~~~~~~~~~~~~~~~~~~~~~~~~~~~~~~~~~~~~~	with the second	
C4 - T4 5	~~~~~~~~~~~~~~~~~~~~~~~~~~~~~~~~~~~~~~				man many	mon man we
Fp1 - T3 ~	MA DAMA MAMMAN		and the second	Anna man	MA which	A Martin and and
13-01 **		and and a second	and	manna and	American	when the man and the
C2 01 W	million		man	~~~~~~~~~~~~~~~~~~~~~~~~~~~~~~~~~~~~~~~	mann	······································
C3 - T3 **		mannon	man	mm mm	Manna	my mm mm
C3 - G2	manna	mymmmmm	monument	mmmm	2 martin martin	www.www.ww
T3 - G2	minimum	man man	mmm	man	munim	min
01 - 62 ~	www	man when when the second secon	monter	mmm	man	www.www.
	~	<u> </u>	~ ~ ~ ~ ~ ~ ~ ~ ~ ~ ~ ~ ~ ~ ~ ~ ~ ~ ~ ~		~ ~ ~	
EUG Com				volt when the		
ENIG	·····			·	,,	
EKG			-land-	Inda dave de	-dandardar	And hand

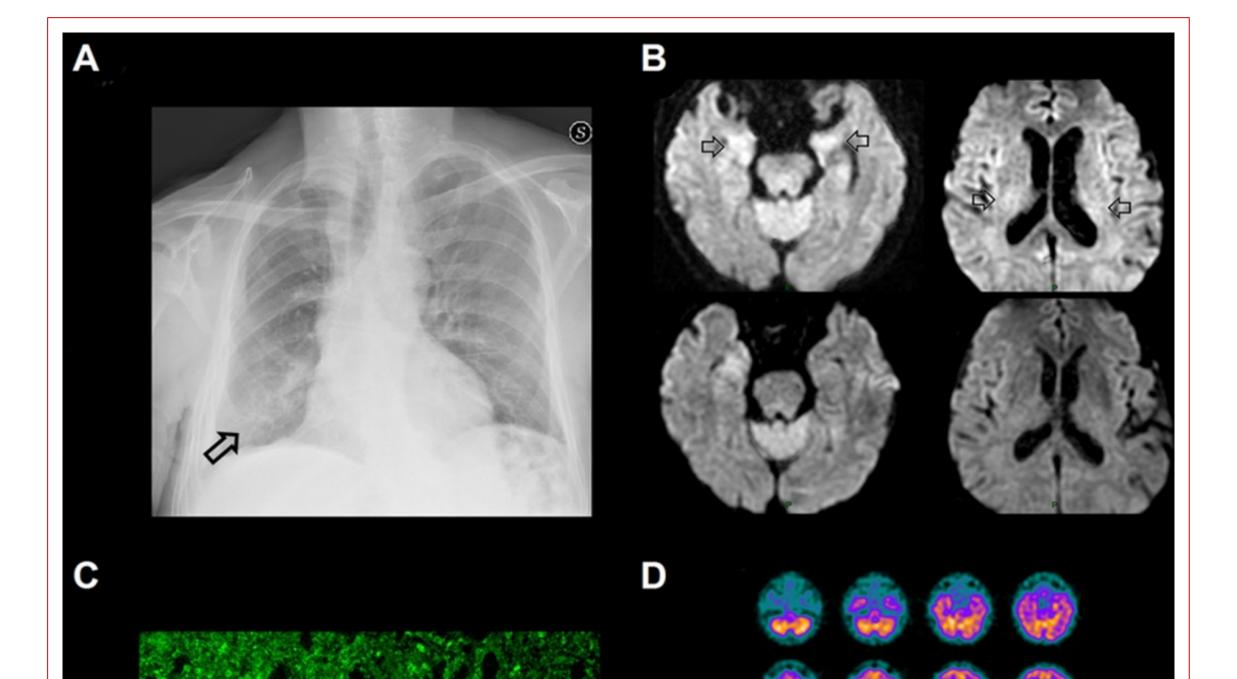

**Discussion:** In our case, the delay between the resolution of encephalitis and the onset of the movement and the sleep disorder suggest that this syndrome may be considered post-encephalitic; the immunohistochemical analysis and the prompt response of the symptoms to Igiv support an immune-mediated pathogenesis. Our hypothesis is that parkisonism and sleep modifications are the expression of an immune-mediated attack of structures in the brainstem. Dysfunction of the ponto-mesencephalic reticular formation may impair arousal reaction, inducing inability to keep the awake state.

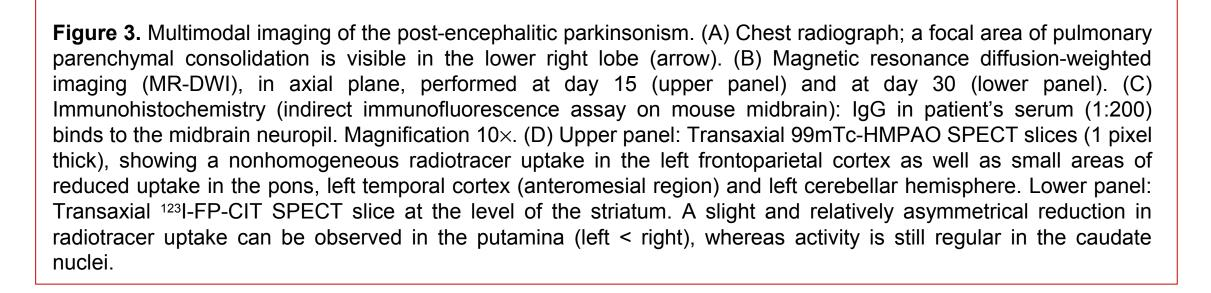

**Conclusions**: Parkinsonism and sleep disorders may be consequences of encephalitis, an immune-mediated pathogenesis is likely, and, consequently, immunotherapy can be beneficial. The polysomnographic monitoring suggests that lethargy, rather than a mere hypersomnia, is the result of a combination of sleep disruption and altered motor control.

**Reference**: Post-Encephalitic Parkinsonism and Sleep Disorder Responsive to Immunological Treatment: A Case Report. Brunetti V, Testani E, Iorio R, Frisullo G, Luigetti M, Di Giuda D, Della Marca G. Clin EEG Neurosci. 2016 Apr 25.





CONCDECCO	
CONGRESSO	NALIUNALE

22-25	<b>OTTOBRE 2016</b> -	- VENEZIA

