

## A case of hypokalemic paralysis, onset of primary hyperaldosteronism

Capaldo G1, Dato C1, Lombardi L1, D'Amore C2, Salvatore T2, Sinisi A3, Fratta M1, Di Iorio G1

- Second Division of Neurology, Second University of Naples
- Department of Internal and Experimental Medicine, Second University of Naples
- Division of Endocrinology, Second University of Naples

#### Introduction

Hypokalemic paralysis (HP) is a condition characterized by recurring episodes of sudden loss of strength associated with low potassium serum levels. Inherited and acquired forms of HP exist. Inherited forms are channelopathies linked to mutations in the sodium, calcium and rarely potassium channels; acquired forms, on the other hand, can be caused by a variety of electrolyte imbalances.

### Presentation and history

A 55-year-old man, NIDDM treated with OHA (metformin), referred a history of recurring loss of strength in the lower limbs. He reported that many episodes had followed periods of intense stress in the workplace; during one of those, he became severely paraparetic and had to be brought to the emergency ward. In that circumstance, blood test showed severe hypokalemia (2,5 mEq/L); the administration of potassium led to clinical remission. A week after he was discharged from the E. R., he was admitted to our department for further evaluation.

#### Neurological examination

Negative

#### Electroneurography & Electromyography

Negative

#### Labolatory values

> Routine blood tests : normal > Sieric electrolytes: normal > Urinary electrolytes: normal > PRL, GH, IGF-1, ACTH, cortisole: normal > Plasmatic Renin: normal



> Plasmatic Aldosterone: 455 pg/ml (7.5-150)

## Recumbent-Saline Infusion Test

Maintaining recumbent position at least 1 h before and during the infusion of 2 | 0.9% normal saline infused intravenously over 4 h. Sampling for renin, aldosterone and potassium drawn before initiation of infusion and after 4 h with continuous monitoring of BP and heart rate

Results: post-infusion renin and aldosterone were normal (Suppressibility)

# **Imaging**

- > MRI brain and spine: moderate pituitary hyperplasia
- > Abdomen ultrasonography: normal finds
- > Abdominal CT scan without and with contrast: bilateral surrenal hyperplasia (FIG.1)

#### Discussion & Conclusions

This case highlights the importance of a full evaluation of both neurological and non neurological factors that can be responsible of a sudden loss of strength; in particular, a thorough collection of medical history and an extensive assessment of the electrolyte and hormonal balance can be a necessary step either for solving the diagnostic riddle either for providing an effective measure for treatment. Particular interest in our case seemed to be the strength deficit as the onset of the disease.

In our case increased serum level of aldosterone was suppressed after saline infusion test, as expected in some cases of idiopatic surrenal hyperplasia (suppressibility in false negative)

So our diagnosis was hypokalemic paralysis caused by primary hyperaldosteronism.

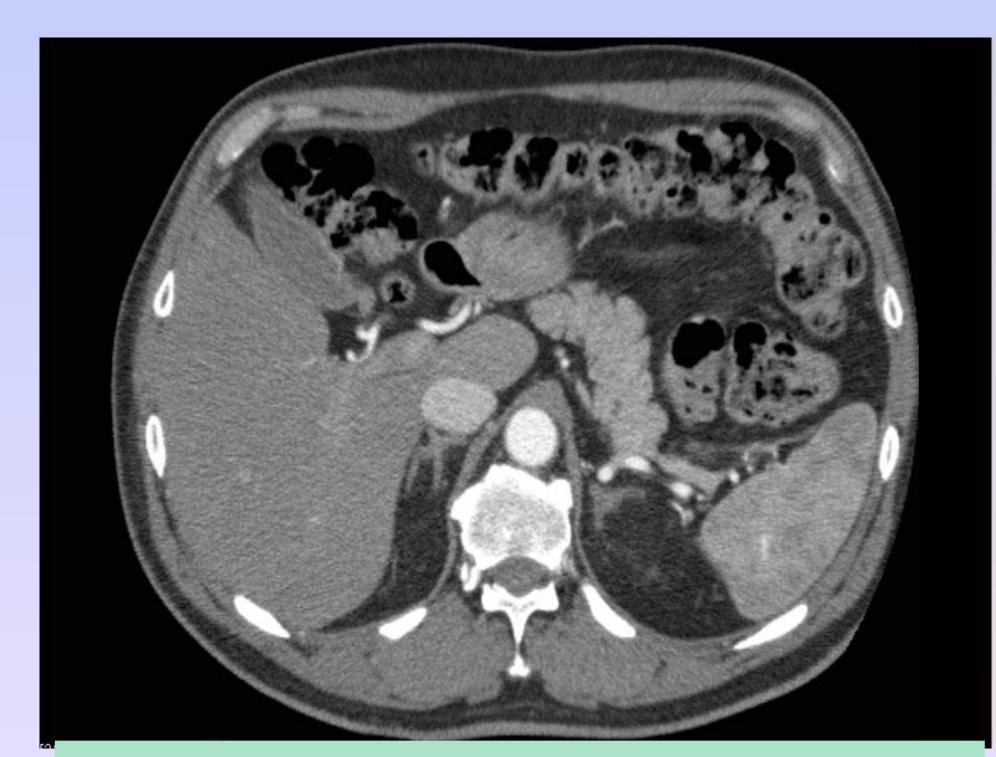

Fig 1. Abdominal CT scan with contrast



Bibliography

Piaditis et al. Progress in aldosteronism: a review of the prevalence of primary aldosteronism in pre-hypertension and hypertension. Eur J Endocrinol. 2015

Arteaga et al. Use of the saline infusion test to diagnose the cause of primary aldosteronism. Am J Med 1985

Rao et al. Aetiological, clinical and metabolic profile of hypokalaemic periodic paralysis in adults: a single-centre experience. Natl Med J India. 2006