

Azienda Ospedaliera **"Istituti Ospitalieri"** di Cremona

UNEXPLAINED SMALL VESSEL DISEASE IN A WOMAN

A. Giossi¹, F. Caprioli¹, M. Crispino², S. Gerevini³, L. Abruzzi¹, A. Arisi¹, G. Baietti¹, C. Costanzi¹, E. Ferrari¹, G. Galli¹, G. Guarneri¹, S. Sessa¹

¹ Operative Unit of Neurology and Neurosurgery, Department of Neurosciences and Osteoarticular, Istituti Ospitalieri of Cremona; ² Operative Unit of Diagnostic and Therapeutic Neuroradiology, Department of Diagnostic Imaging, Istituti Ospitalieri of Cremona; ³ Neuroradiology, Head-Neck Department, IRCSS San Raffaele

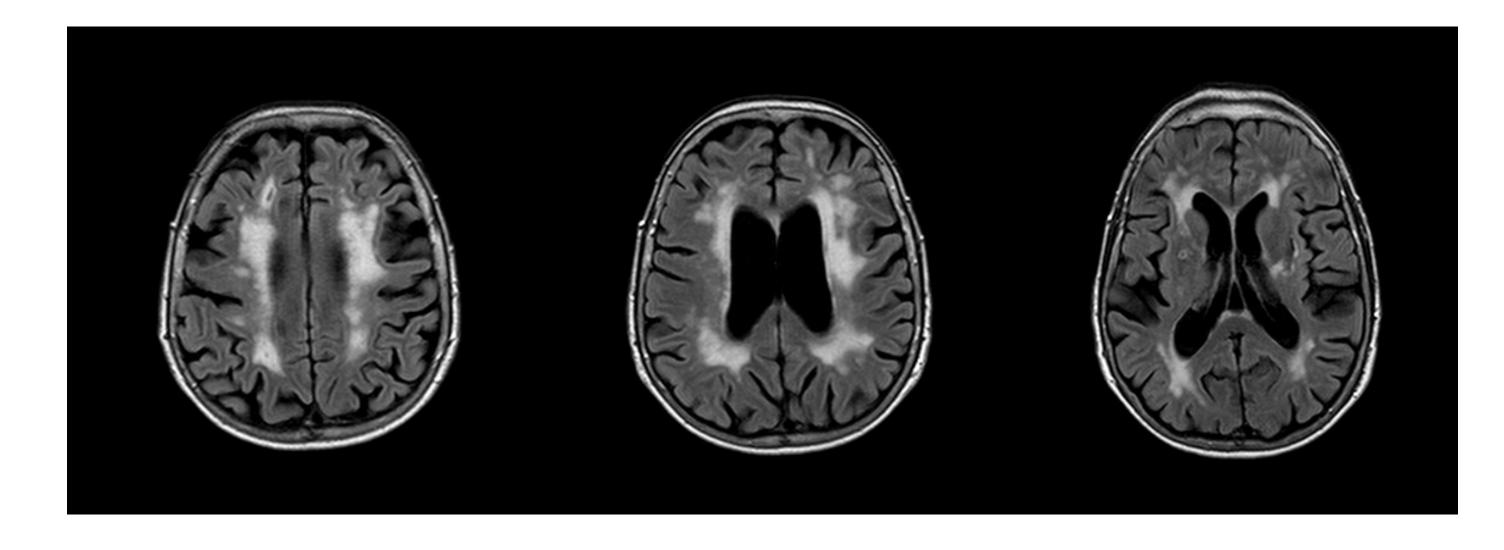

Background - Small vessel disease refers to a group of pathological processes affecting arteries and veins, whose consequences on brain parenchima neuroimaging present as lacunar infarct, diffuse white matter lesions and haemorrhages. Hypertension and cerebral amyloid angiopathy are the more frequent causes in elderly.

Fig. 1: MRI T2/FLAIR sequences: multifocal, confluent hyperintensities in the deep and periventricular white matter

Discussion - Fabry disease is an X-linked rare lysosomal storage disorder with an estimated incidence of 1 in 50,000 males that results from the deficiency of the enzyme α galactosidase A. Affected hemizygous males may display all the characteristic signs of the disease; more recently, lateonset variant have been described with isolated cardiac, cerebrovascular, and/or renal disease. Disease in female has milder clinical manifestations, but recent studies showed that cardiac, cerebrovascular or abnormal renal function were present in about 91% of mutation-carrier females. The mutation present in our patient is a missense mutation described during a Italian screening among 37,104 consecutive newborn males. Apparently the carrier mother was asymptomatic, but her age was not reported. On the contrary, in our patient the mutation was associated with a quite severe phenotype. Early detection would have prompted therapeutic intervention in order to delay or prevent complications of the disease, especially renal and cardiac involvement. This case highlights the relevance of considering, in the presence of unexplained leukoencephalopathy, the diagnosis of Fabry also in women in whom the disease is still commonly underevaluated.

Case Report - A caucasian 73-year old female was admitted to our Department for the acute onset of confusional state and fall to the ground. Familial history was unremarking. The patient had a history of seizures from youth, transient ischemic attack, kidney transplant for renal failure since of 60; classical the age cerebrovascular risk factors were absent. At admission neurological examination was otherwise normal except for slow thinking and poor judgment, and reduction of tendon reflexes; she complained pain and distal numbress at the extremities. Lipid profile, glycemia, homocysteine and screening for thrombophilia were normal. MRI showed multifocal, discrete and confluent T2/FLAIR hyperintensities in the deep and periventricular white matter due to small vessels involvement, with no contrast enhancement. T2 GE did not show typical features of cerebral amyloid angiopathy (Fig 1). Re-evaluation of antecedent MR, performed when patient was 50 years-old because of epilepsy, revealed similar, less pronounced, findings. though Considering the history of renal failure, the presence of painful peripheral neuropathy and the neuroradiological evidence of diffuse leukoencephalopathy, genetics for Fabry disease was performed revealing a heterozygous mutation (c.197A>G p.E66G) mutation in the GLA gene.

References:



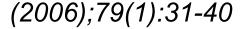

Pantoni L. Cerebral small vessel disease: from pathogenesis and clinical characteristics to therapeutic challenges. Lancet Neurol. (2010);9(7):689-701 Keleday E. Follgiebel A. Hilz M.J. Sime K. Carupa P. Phan T.C. Politoi, J. Manara P. Purlina A. Carebravagular involvement in Febru disease: current status of knowle

Kolodny E, Fellgiebel A, Hilz MJ, Sims K, Caruso P, Phan TG, Politei J, Manara R, Burlina A Cerebrovascular involvement in Fabry disease: current status of knowledge. Stroke (2015);46(1):302-13