PROGRESSIVE MULTIFOCAL LEUKOENCEPHALOPATHY (PML): A DIAGNOSIS TO **KEEP IN MIND IN THE ERA OF MONOCLONAL AND IMMUNOSOPPRESSIVE THERAPIES.**

Introna A, Tappatà M, Mancino PV, Leante R, Brancasi B, Perrucci I, Prudenzano AMP, Gerevini S*, Simone IL and Tortorella C.

Departments of Basic Medical Sciences, Neurosciences and Sense Organs, University of Bari; *Neuroradiology Unit, head and neck department, San Raffaele Scientific Institute, Milan

INTRODUCTION: PML is a rare subacute, demyelinating disease of the central nervous system, by the reactivation of JC virus in caused immunocompromised patients [1]. <u>latrogenic PML must</u> be taken in mind as possible adverse event in patients assuming immunosuppressive or immunomodulating therapies.

CASE REPORT: A 54 years old Caucasian woman, with a diagnosis of **Multiple Myeloma** (IgG-k IIIA), just treated with chemotherapeutic drugs and stem cells

FIGURE 1

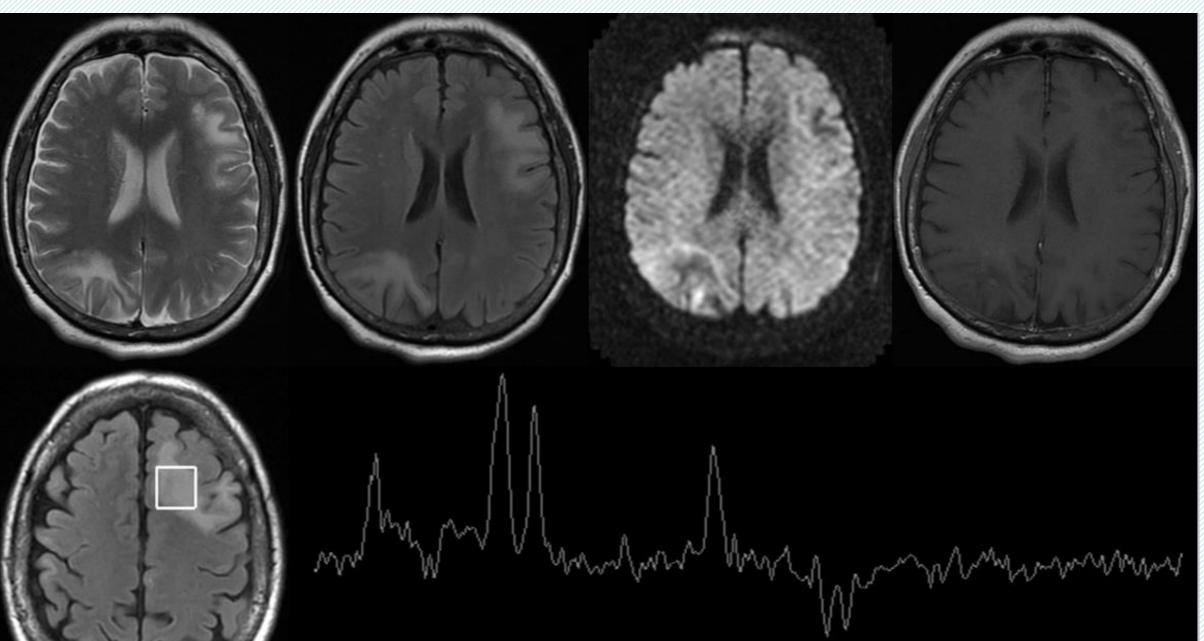

transplantation, was admitted to neurological unit because of the onset of visual disturbances and bradypsychism since 3 weeks. Chemotherapeutic drugs have been already stopped since 3 months according to hematological judgment. At the admission, the neurological examination revealed left hemianopsia and mild right arm motor deficit. The MMSE was 14,74. CT scan showed hypodense areas in left frontal and right parieto-occipital lobe, interpreted as vascular lesions. These lesions appeared hyperintense on T2 and FLAIR-weighted **MR** scans; they spared the grey matter and did not enhance after Gd administration. The diffusion-weighted images showed diffusion restriction at lesion periphery in contrast to the core. Proton MR spectroscopy showed a reduction of NAA, an increase of choline-compounds and myo-inositol and the presence of the signal of lactate (Figure 1). **CSF** showed the presence of 235 copies/ml of JCV DNA. The lymphocyte subset count showed an inversion of CD4+/CD8+ ratio in the peripheral blood. HIV test was negative. A diagnosis of PML was made. Patient underwent treatment with Mirtazapine 30 mg/day. After one month, in spite of a progressive improvement of clinical status, MRI showed an increase of the size of lesions, which were still unenhancing after Gd administration (Figure 2). CD4+/CD8+ ratio in peripheral blood was increased. Three months after onset, a new lumbar puncture was performed. <u>No copy</u> of JCV genome was found in the CSF. Intrathecal IgG oligoclonal synthesis was now observed. MRI showed a reduction of the size of the PML related lesions and a reduction of the signal of cholinecompounds at 1H-MRS (Figure 3). Neurological examination showed only mild left hemianopsia and the MMSE was 27,9.



FIGURE 2

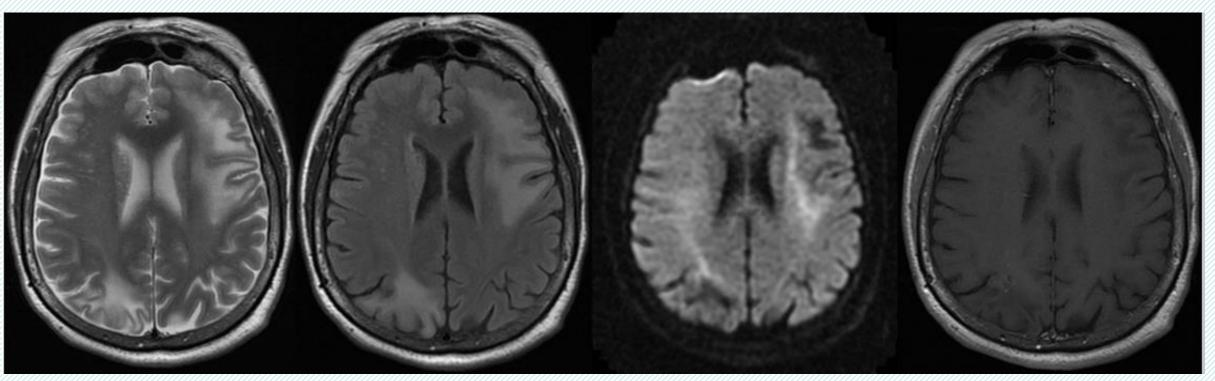

FIGURE 3

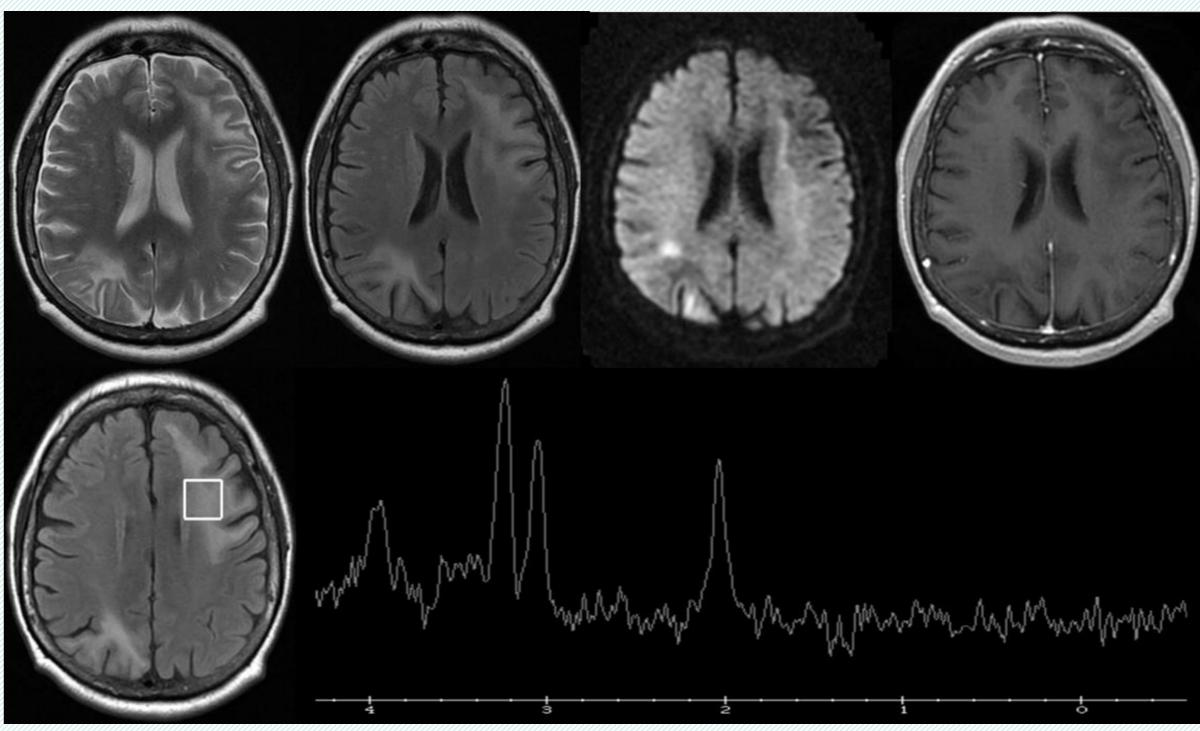

CONCLUSIONS: Early diagnosis is the only therapeutic chance in iatrogenic PML because of the lack of therapeutic options except for stopping the causative drug [2]. Few cases of PML in patients with Multiple Myeloma have been described [3]. Favorable outcome in our patient is probably related to the timing of JCV infection (after the discontinuation of immunosuppressive drugs). Clinicians need to remind that MRI allows recognizing PML lesions far before clinical **symptoms**. Nevertheless, our observation supports that the improving of MR features may be slower than clinical benefit and JCV DNA disappearance.

REFERENCES: 1. Ferenczy MW, Marshall LJ, Nelson CD, Atwood WJ, Nath A, Khalili K, Major EO. Molecular biology, epidemiology, and pathogenesis of progressive multifocal leukoencephalopathy, the JC virus-induced demyelinating disease of the human brain. Clin Microbiol Rev. 2012 Jul;25(3):471-506 2. Carruthers RL, Berger J. Progressive multifocal leukoencephalopathy and JC Virus-related disease in modern neurology practice. Mult Scler Relat Disord. 2014 Jul;3(4):419-30 3. Mungunkhuyag M, Harada M, Abe T, Fujita K, Matsui N, Kaji R. Longitudinal monitoring with multiple MR techniques in a case of progressive multifocal leukoencephalopathy

associated with multiple myeloma. Magn Reson Med Sci. 2014;13(1):55-9



