



#### EOSINOPHILIC GASTRITIS IN A PATIENT WITH MULTIPLE SCLEROSIS AND CELIAC DISEASE TREATED WITH DIMETHYL FUMARATE.

# **Buscarinu MC**; Fornasiero A; Romano S; Coarelli G; Mechelli R; Mattei G; Annibale B\*; Orzi F; Ristori G; Salvetti M.\_

Centre for Experimental Neurological Therapies (CENTERS), Neurology and Department of Neurosciences, Mental Health and Sensory Organs, Sapienza University of Rome, Italy; \*Digestive and Liver Disease Unit, Department of Medical and Surgery Sciences and Translational Medicine, Sant'Andrea Hospital, Sapienza University Rome, Rome,

#### **Objectives:**

a woman of 58 years with clinical history of migraine and of celiac disease and recent diagnosis of multiple sclerosis, who presented eosinophilic gastritis during oral therapy with dimethyl fumarate

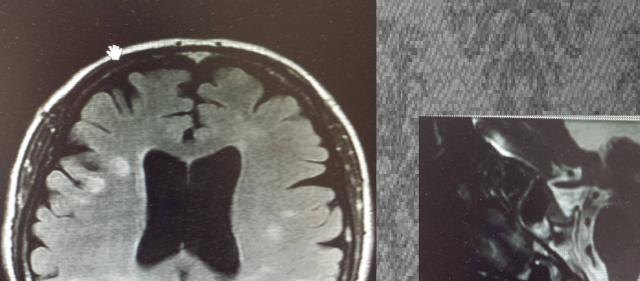

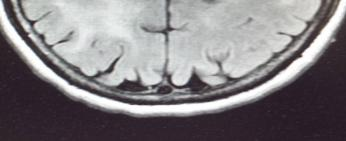

#### Materials and methods:

The patient initiated dimethyl fumarate in June 2014, beginning with the titration, as required by the data sheet. After two weeks of treatment, the patient complained of nausea, vomiting, diarrhea, chest and abdominal (mainly epigastric) pain and hypotension, all more intense and prolonged than expected. The patient underwent cardiological and gastroenterological evaluations, routine blood tests including cardiac enzymes, lipase, amylase

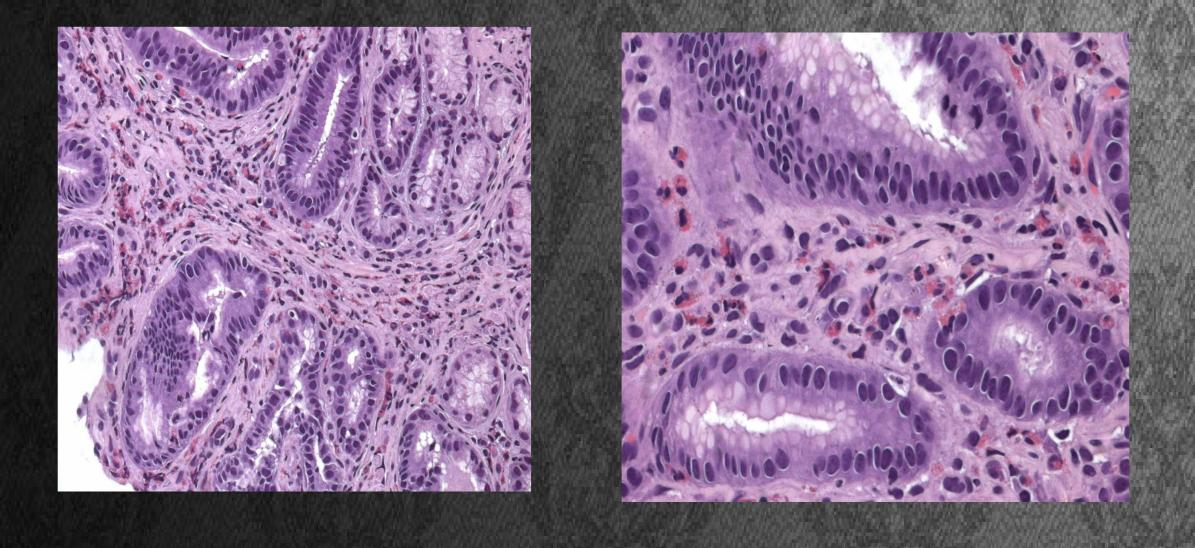

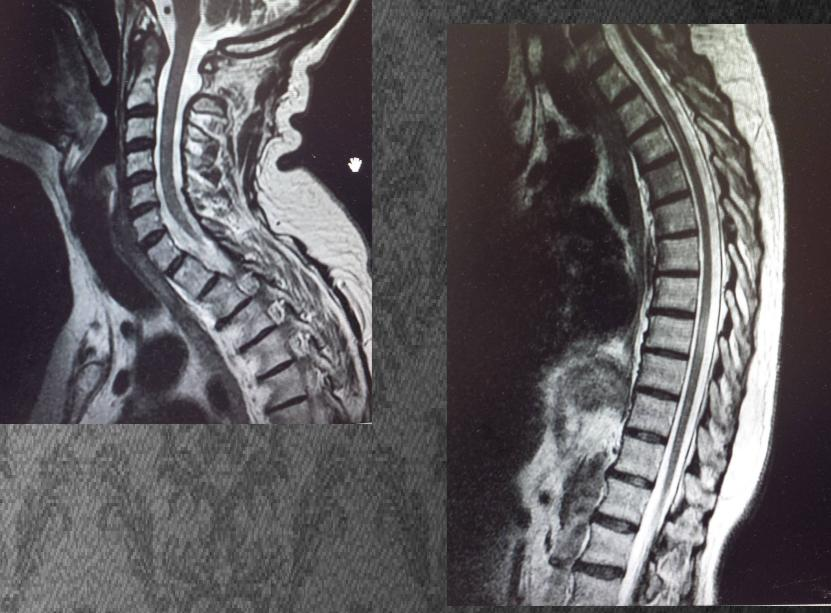

#### **Results:**

The patient, after two weeks of suspension, restarted therapy with a low dose (240 mg/day), with a good tolerability. After one month of treatment, the blood cell counts documented important eosinophilia (Eos:25.4 %) with a gastric biopsy showing antral and fundic gastritis, rich in eosinophilic component. Because of the suspect of eosinophilic gastritis, the treatment was again suspended and a new gastroscopic evaluation planned at two months. The follow-up evaluation showed a remarkable improvement of the eosinophilic gastritis.

Ematossilina/eosina 20X

Ematossilina/eosina 40X

### **Discussion and Conclusions:**

This is the first report of an association between dimethyl fumarate therapy and eosynophilic gastritis in MS. A single case, in the absence of plausible pathophysological mechanisms, cannot establish a causal link between treatment and adverse event. Furthermore, the coexistence of celiac disease adds another element of uncertainty. However, in the presence of severe gastrointestinal symptoms, an eosinophilic gastritis should be suspected and the therapy suspended as this may lead to a very good recovery.

1) Sachin B Ingle, Chitra R Hinge: "Eosinophilic gastroenteritis: An unusual type of gastroenteritis"; World J Gastroenterol 2013 August 21

## Joohee Lee, Ross Dierkhising, Tsung-Teh Wu, Jeffrey Alexander, Catherine Weiler: "Eosinophilic Gastrointestinal Disorders (EGID) with Peripheral Eosinophilia: A Retrospective Review at Mayo Clinic"; Springer Science+Business Media, LLC 2011 Phillips JT1, Hutchinson M2, Fox R3, Gold R4, Havrdova E: "Managing flushing and gastrointestinal events associated with delayed-release dimethyl fumarate: Experiences of an international panel" Mult Scler Relat Disord. 2014 Jul;3(4):513-9